



# Positive Outcome in a Pregnancy with Anti-kell Alloimmunization Treated with Intravenous Immunglobulin and Therapeutic Plasma Exchange Despite Persistence of High Titre Antibody: A Case Report

Cinzia Vio <sup>a</sup>, Anna Colpo <sup>a</sup>, Luca Collodel <sup>b</sup>,  
Piero Marson <sup>a,c++</sup> and Gianluca Gessoni <sup>b,d+++\*</sup>

<sup>a</sup> Transfusion and Immunohematology Service, University Hospital, Padua, Italy.

<sup>b</sup> Transfusion and Immunohematology Service, Dell' Angelo General Hospital, Mestre, Venice, Italy.

<sup>c</sup> Department of Transfusion Medicine, Padua Prefecture, Italy.

<sup>d</sup> Department of Transfusion Medicine, Venice Prefecture, Italy.

## Authors' contributions

This work was carried out in collaboration among all authors. All authors read and approved the final manuscript.

## Article Information

DOI: <https://doi.org/10.9734/ibrr/2024/v15i3339>

## Open Peer Review History:

This journal follows the Advanced Open Peer Review policy. Identity of the Reviewers, Editor(s) and additional Reviewers, peer review comments, different versions of the manuscript, comments of the editors, etc are available here: <https://www.sdiarticle5.com/review-history/119022>

Case Report

Received: 12/04/2024

Accepted: 19/06/2024

Published: 24/06/2024

## ABSTRACT

**Background:** Few reports have been published about the current clinical management of anti-Kell alloimmunization in pregnancy; its low frequency of occurrence means that the few long series published have covered an extensive time period in which different treatment approaches have

<sup>++</sup> Director;

\*Corresponding author: E-mail: [gianluca.gessoni@aulss3.veneto.it](mailto:gianluca.gessoni@aulss3.veneto.it);

**Cite as:** Vio, Cinzia, Anna Colpo, Luca Collodel, Piero Marson, and Gianluca Gessoni. 2024. "Positive Outcome in a Pregnancy With Anti-Kell Alloimmunization Treated With Intravenous Immunglobulin and Therapeutic Plasma Exchange Despite Persistence of High Titre Antibody: A Case Report". *International Blood Research & Reviews* 15 (3):1-6. <https://doi.org/10.9734/ibrr/2024/v15i3339>.

overlapped. The objective of the present paper is to present our experience in the clinical management of a pregnant woman who was positive for the anti-Kell antibody.

**Materials and Methods:** The laboratory follow-up included the weekly measurement of the antibody titre, and identification of the paternal and fetal genotype. The clinical management included TPE and IVIG administration. Obstetric monitoring included ultrasonographic monitoring of the fetus.

**Case Description:** We report a case of anti-Kell alloimmunization with high antibody titre at first observation. Testing for fetal DNA circulating in maternal blood confirmed positivity for KEL1 gene. The patient underwent fifteen sessions of TPE after 18 weeks of gestational age, followed by weekly IVIG infusion, which continued until 27 weeks of pregnancy. Anti-Kell titres were measured before and after each TPE session.

The patient had no need for IUBT and delivered by cesarean section at 34 weeks of gestational age. Pregnancy resulted in a live birth with mild HDFN.

**Discussion:** HDFN is a potentially lethal complication of alloimmunization, and IUBT is the standard treatment for severe fetal anemia. TPE and IVIG are two alternative treatment modalities described in the literature to avoid or postpone the need for IUBT transfusion. In the case reported, despite any substantial change in antibody titre, pregnancy resulted in a live birth. This result suggests that the use of TPE and IVIG in alloimmunization during pregnancy could be an effective treatment strategy.

*Keywords: Anti-Kell; hemolytic disease of fetus and newborn; therapeutic plasma exchange; pregnancy.*

## 1. INTRODUCTION

Kell blood-group system consists of 23 antigens allocated on a transmembrane protein (Molecular Weight 93KD) encoded by a single gene located on chromosome 7 (7q33). Kell antigens are expressed only by erythroid progenitor cells and mature erythroid cells. Kell blood-group system is considered relevant in transfusion medicine because anti-Kell can both cause life-threatening Post Transfusion Hemolytic Reactions (PTHR) and severe Hemolytic Disease of Fetus and Newborn (HDFN) [1-3].

It seems interesting to note how clinical and laboratory findings in HDFN mediated by anti-Kell antibodies differs in several ways respect to classical HDFN mediated by anti-D antibodies. In anti-Kell HDFN, fetuses have very low hemoglobin concentration with lower numbers of circulating reticulocytes and normoblasts. Moreover the concentrations of bilirubin in amniotic fluid and in fetal or neonatal serum are relatively low [4,5]. In addition, the titre of anti-Kell antibodies in maternal serum correlates poorly with the degree of fetal anemia. These observations suggest that in Kell alloimmunization fetal anemia is caused by the suppression of erythropoiesis, in addition to hemolysis [6-9].

In women with alloimmunization, in the intent to prevent the insurgence of a HDFN, Therapeutic

Plasma Exchange (TPE) in addition to Intra Venous Immune Globulin (IVIG) administration are sometimes used with the aim of mitigating the disease and to prevent the need of Intra Uterine Blood Transfusion (IUBT). Guidelines of the American Society for Apheresis (ASFA) suggest that allo-immunization in pregnancy is a recognized indication of TPE (with a category III indication), on the basis of a risk assessment performed for each individual case [10-12].

In this paper we report a case of a pregnant woman presenting a high titre anti-Kell antibody who had a previous normal pregnancy. We describe the protocol used for management, antibody titration, fetal monitoring results, and fetal/neonatal outcomes.

## 2. LABORATORY METHODS

For routine immunohematology analysis in our laboratory adopted a fully automated gel test (DG Gel) supplied by Grifols and for ABO grouping (Forward and reverse group), D typing, Rh and Kell adopted fully automated system by Neo Iris Immucor.

Our extended serological typing profiles include the characterization for ABO, C, E, c, e, K, k, Kpa, Kpb, Fya, Fyb, Jka, Jkb, M, N, S, s, Lua, Lub, P1, Xga, Lea, Leb, using a fully automated gel test method (DG Gel) supplied by Grifols.

For genotyping, we adopted the microarray-based Immucor BioArray HEA v1.2 BeadChip kit supplied by Werfen that involves characterization for C, E, c, e, V, VS, K, k, Kpa, Kpb, Jsa, Jsb, Fya, Fyb, Fyb-weak, Fy-null, Jka, Jkb, M, N, S, s, U-var, U-neg, Lua, Lub, Dia, Dib, Doa, Dob, Hy, Joa, Coa, Cob, Sc1, Sc2, LWa, LWb, U<sup>var</sup>, *P and Red Blood Cells typing : ID CORE-XT-BLOOD CHIP - GRIFOLS.*

Laboratory methods have been validated before routine utilization.

### 3. CASE DESCRIPTION

SM, a 31-year-old Caucasian woman, was referred to our centre on December 22th, 2022, to evaluate the positivity of the Indirect Antiglobulin Test (IAT), occasionally encountered during a routine pregnancy monitoring carried out at an external laboratory.

Her previous medical history reported a nephrectomy for polycystic kidney and hypothyroidism on hormone replacement therapy. No history of blood transfusion was recorded.

Obstetric history reported a previous pregnancy in 2020. The first pregnancy was uncomplicated and delivered at 38 weeks of gestation by cesarean section, she had a healthy male newborn (blood type: A RhD positive, CCee Kk, Direct Antiglobulin Test (DAT) negative), with no evidence of anemia or jaundice.

Actually, SM was on the 12th week of gestation, blood type A RhD positive, Ccee kk, DAT negative, IAT positive for presence of an anti-Kell antibody with titre 1024. Her husband: PFe, Caucasian, age 38, A RhD positive CCee Kk. In both subjects extensive red blood cell phenotyping and genotyping were performed, (Table 1). Moreover, a molecular analysis of the fetal DNA in maternal blood was performed at Sanguin Diagnostiek - Amsterdam, showing, on January 12<sup>th</sup>, 2023, that the fetus was K positive. Upon referral to our centre for management of her second pregnancy at 12 weeks of gestational age, in a first phase we performed a policy of watchful waiting, by monitoring the antibody titre on a weekly basis, ensuring that a portion of the maternal plasma is frozen for future evaluations. From a gestational age of 18 weeks, in an attempt to prevent the onset of HDFN, it was agreed with the patient to carry out a treatment based on the execution of a TPE procedure once a week in association with the administration of IVIG. TPE sessions were performed using a Spectra Optia apheresis system (Terumo BCT, Lakewood, CO, USA), by processing 1.5 plasma volumes in each session and using 5% albumin in normal saline, as a replacement fluid. Usually, the anti-Kell titre decreases by one dilution after a single TPE session. Weekly IVIG was administered, immediately after the second TPE session, at a dose of 1 gram per kg of body weight. From gestational age of 26 weeks TPE treatment was stopped due to SARS.CoV19 swab positivity and weekly 1 g/Kg administration continued until

**Table 1. Serotyping and genotyping for SM (mother), PFe (father) and PFr (newborn)**

	<b>SM (mother)*</b>	<b>PFe (father)*</b>	<b>PFr (newborn)**</b>
ABO	A	A	A
RhD	Positive	Positive	Positive
RhCE	Ccee	CCee	Ccee
Kell	kk	Kk	Kk
Penney	Kpa-Kpb+	Kpa-Kpb+	Kpa-Kpb+
Sutter	Jsa-Jsb+	Jsa-Jsb+	Jsa-Jsb+
MNSs	M+N-S+s+	M+N+S-s+	M+N+S+s+
Kidd	Jka-Jkb+	Jka-Jkb+	Jka-Jkb+
Duffy	Fya+Fyb+	Fya+Fyb-	Fya+Fyb-
Scianna	Sc1+Sc2-	Sc1+Sc2-	not tested
Lewis	LWa-LWb-	LWa-LWb+	not tested
Lutheran	Lua-Lub+	Lua-Lub+	Lua-Lub+
Dombrok	Doa+Dob+	Doa+Dob+	not tested
Colton	Coa+Cob-	Coa+Cob-	Coa+Cob-
Diego	Dia-Dib+	Dia-Dib+	Dia-Dib+
Cartwright	not tested	not tested	Yta+Ytb-

\*) Serotyping and genotyping were performed at first observation in dell'angelo hospital in Mestre.

\*\*) Serotyping and genotyping were performed at birth in the university hospital in Padua

**Table 2. Titre of anti-kell antibody and fetal hemoglobin**

Date	Anti-Kell titration*	Fetal Hb g/L**
12/22/22	1024	Not tested
12/27/22	1024	Not tested
01/05/23	512	Not tested
01/15/23	512	Not tested
→ 01/23/23	1024	99
01/30/23	512	118
02/09/23	512	114
02/16/23	256	118
02/23/23	256	118
02/27/23	256	126
03/02/23	256	115
03/09/23	256	107
03/16/23	512	109
03/30/23	512	124
04/06/23	512	127
04/13/23	1024	104
04/20/23	1024	132
04/27/23	512	133
05/04/23	512	129

\*) Anti-Kell titer evaluation was performed before TPE sessions

\*\*) fetal hemoglobin was evaluated considering the flow velocity in MCA. The red arrow indicates the date of the first TPE procedure



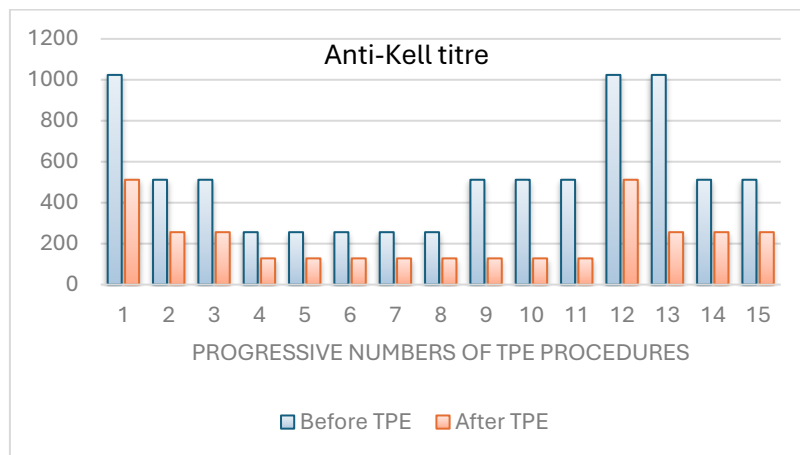

**Fig. 1. Anti-Kell antibody titre before and after each TPE procedure**

delivery. Moreover, evaluation of Peak Systolic Velocity (PSV) of Median Cerebral Artery (MCA), with fetal hemoglobin estimation was performed (Table 2). The fetus did not develop signs of fetal hydrops throughout the follow-up period, none IUBT procedure was performed. The titre of anti-K fluctuated throughout the pregnancy from 1024 to 256, reaching 512 at the time of delivery(Fig. 1).

The mother delivered by elective caesarean section on day May 15<sup>th</sup>, 2023, at 34 weeks of gestation. Apgar's score was 9/10/10 at

1'5'10'minutes. PFr, a male newborn weighed 2,730 g, and his Hct was 36%. The forward grouping of the cord blood sample showed that blood group A RhD positive, IAT positive due to passively transmitted maternal anti-K IgG antibody, DAT was positive (+++++) for IgG; surprisingly, phenotyping for the K antigen was negative, thus a genotyping was performed, confirming positivity for KEL1. The newborn was jaundiced and required double phototherapy, but did not require any blood transfusion. He was discharged at the age of 10 days in good condition. Repeated investigations at four weeks

and six 6 months after delivery confirmed the infant's blood group was A RhD positive, Ccee, Kk, antibody screening performed on infant plasma and DAT were negative.

#### 4. DISCUSSION

TPE and IVIG have been used as immunomodulatory measures in many conditions. Several case reports, case series, and case-control studies support the effectiveness and safety of their use, separately or in combination, in patients at risk of early HDFN to delay or avoid the need for IUBT. In women with clinically significant red cell alloantibodies, titration of alloantibodies during pregnancy is recommended to allow physicians to identify pregnancies having the highest risk of fetal anemia. A titre of 16 (or a rising titre) is usually considered clinically significant and indicates the need for more frequent clinical or imaging fetal monitoring. An exception is anti-K, where the risk of HDFN is considered high at any titre. After identification of a fetal maternal alloimmunization and the need for frequent monitoring is established during pregnancy antibody titration is frequently monitored [13-15].

One of the essential findings among our patient was that clinical response was achieved despite the lack of a significant drop in antibody titre. In other studies, antibody titre dropped significantly after apheresis and remained low during IVIG therapy. Anti-D and anti-K are both IgG antibodies recognized to have the potential for causing severe HDFN. However anti-K has a unique suppressive effect on fetal erythroid progenitors, in addition to antibody-mediated hemolysis. Therefore, in anti-Kell HDFN the fetal anemia is often much more marked than what is suggested by the fetal bilirubin values [16,17].

Patients may require apheresis treatment during pregnancy for many indications, and the procedure is associated with a high safety profile. However, a group of common complications may be encountered by all patients undergoing TPE, including central venous access complications (e.g., thrombosis, bleeding, and infection), citrate toxicity (presenting with hypocalcemia), arterial hypotension (mostly by vasovagal mechanism), and transfusion reactions (when plasma is used as replacement fluid). The risks of these complications are similar in pregnant women, with a higher risk of hypotension and resultant fetal distress [18,19].

The case described in this report presented a further point of interest because, at birth, the

newborn resulted Kell negative at routine serological assay, but genotyping confirmed the presence of both Kel1 and KEL2 gene, therefore predicting a Kell/Cellan phenotype. This discrepancy was resolved four weeks after birth, thus hypothesizing a masking of the antigen by the high dose maternal IVIg treatment during pregnancy.

#### 5. CONCLUSION

Based on the available literature, TPE and IVIG are effective measures to delay the need for IUBT in pregnant women with alloimmunization at risk of early HDFN. However, the published regimens are widely variable, and further studies are required to determine the most effective strategy. Nevertheless, a successful pregnancy may be achieved despite persistent high antibody titre.

#### DISCLAIMER (ARTIFICIAL INTELLIGENCE)

Authors hereby declare that NO generative AI technologies such as Large Language Models (ChatGPT, COPILOT etc.) and text-to-image generators have been used during writing or editing of the present manuscript

#### CONSENT

As per international standards or university standards, patient(s) written consent has been collected and preserved by the author(s).

#### ETHICAL APPROVAL

As per international standards or university standards written ethical approval has been collected and preserved by the author(s).

#### COMPETING INTERESTS

Authors have declared that no competing interests exist.

#### REFERENCES

1. Reid ME, Lomas-Francis C, Olsson ML. The blood group antigen facts book. Third Edition, Elsevier, London; 2012.
2. Schenkel-Brunner H. Human blood groups, chemical and biochemical basis of antigen specificity. Third Edition, Springer, Wien; 2012.
3. Gessoni G. Immunohematology. In: Clinical and Laboratory Medicine Textbook, Ciaccio M Editor. First edition, Springer, London; 2024.
4. Moise Jr KJ. Red blood cell alloimmunization in pregnancy. In: Seminars

- in hematology WB Saunders. 2005;42(3): 169-178.
5. Sun JB. The prenatal intervention of pregnancy complicated with anti-Kell isoimmunization: a review. *The Journal of Maternal-Fetal & Neonatal Medicine*. 2021;34(17):2893-9.
  6. Caine ME, Mueller-Heubach E. Kell sensitization in pregnancy. *Am J Obstet Gynecol*. 1986;154:85-90. DOI: 10.1016/0002-9378(86)90398-4.
  7. Mayne KM, Bowell PJ, Pratt GA. The significance of anti-Kell sensitization in pregnancy. *Clin Lab Haematol*. 1990;12: 379-85. DOI: 10.1111/j.1365-2257.1990.tb00349.x
  8. Awowole I, Cohen K, Rock J, Sparey C. Prevalence and obstetric outcome of women with red cell antibodies in pregnancy at the Leeds teaching hospitals NHS trust, West Yorkshire, England. *Eur J Obstet Gynecol Reprod Biol*. 2019;237: 89-92. DOI: 10.1016/j.ejogrb.2019.04.016
  9. Vaughan JI, Manning M, Warwick RM, Letsky EA, Murray NA, Roberts IA. Inhibition of erythroid progenitor cells by anti-Kell antibodies in fetal alloimmune anemia. *N Engl J Med*. 1998; 338: 798-803. doi: 10.1056/NEJM199803193381204.
  10. Santiago JC, Ramos-Corpas D, Oyonarte S, Montoya F. Current clinical management of anti-Kell alloimmunization in pregnancy. *Eur J Obstet Gynecol Reprod Biol*. 2008; 136:151-4. DOI: 10.1016/j.ejogrb.2007.03.003.
  11. Hosseini MS, Jafari L, Shiri Heris R, Gharehbaghian A. Red blood cell alloimmunization in Iran: A Comprehensive review of the literature. *Asian J Transfus Sci*. 2020;14: 4-8. DOI: 10.4103/ajts.AJTS\_137\_17
  12. Connelly-Smith L, Alquist C, Aquilino N. Guidelines on the use of therapeutic apheresis in clinical practice – evidence-based approach from the writing committee of the American society for apheresis. *J Clin Apher*. 2023;138:77-278. DOI: 10.1002/jca.22043
  13. Grant SR, Kilby MD, Meer L, Weaver JB, Gabra GS, Whittle MJ. The outcome of pregnancy in Kell alloimmunisation. *BJOG*. 2000;107:481-5. DOI: 10.1111/j.1471-0528.2000.tb13266.x
  14. McKenna DS, Nagaraja HN, O'Shaughnessy R. Management of pregnancies complicated by anti-Kell isoimmunization. *Obstet Gynecol*. 1999;93: 667-73. DOI: 10.1016/s0029-7844(98)00491-8.
  15. Flesiopoulou I, Pouliakis A, Politou M, Dourouki A, Damaskos C, Koutsouri T, Papakonstantinou M, Soulikis V, Tsantes A, Valsami S. Red blood cell alloantibody titration - Does the titration method matter? *Clin Lab*. 2020;66. DOI: 10.7754/Clin.Lab.2019.191021
  16. Weiner CP, Widness JA. Decreased fetal erythropoiesis and hemolysis in Kell hemolytic anemia. *Am J Obstet Gynecol*. 1996;174:547-51. DOI: 10.1016/s0002-9378(96)70425-8. PMID.
  17. Goh JT, Kretowicz EM, Weinstein S, Ramsden GH. Anti-Kell in pregnancy and hydrops fetalis. *Aust N Z J Obstet Gynaecol*. 1993;33:210-1. DOI: 10.1111/j.1479-828x.1993.tb02397.x.
  18. Patris M, Holoye A, Goldman D, De Coninck C, Colard M. Successful management of severe Kell alloimmunization in pregnancy with intravenous immune globulin. *Transfus Apher Sci*. 2024;63:103868. DOI: 10.1016/j.transci.2023.
  19. Colpo A, Marson P, Pavanello F, Tison T, Gervasi MT, Zambon A, Ruffatti A, De Silvestro G, Hoxha A. Therapeutic apheresis during pregnancy: A single center experience. *Transfus Apher Sci*. 2019;58:652-658. DOI: 10.1016/j.transci.2019.07.009.

© Copyright (2024): Author(s). The licensee is the journal publisher. This is an Open Access article distributed under the terms of the Creative Commons Attribution License (<http://creativecommons.org/licenses/by/4.0>), which permits unrestricted use, distribution, and reproduction in any medium, provided the original work is properly cited.

*Peer-review history:*

The peer review history for this paper can be accessed here:

<https://www.sdiarticle5.com/review-history/119022>